Cross-Examination of a Child Abuse Expert: Guide on Do's and Don'ts

> Dr. Charles Niesen Tilisha Martin Marymichael Miatovich

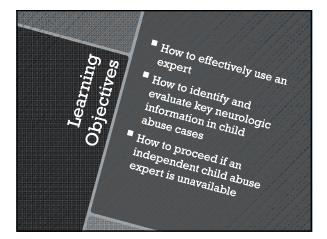





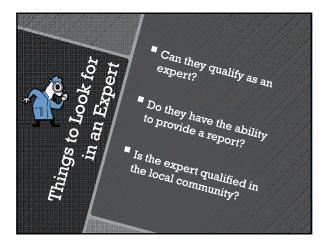





### B Petition on Laura Is this Child Abuse?

1: On or about September 5, 2011, the child was brought to Children's Hospital w was discovered the child had small subdural hematomas which injuries are of su ature, as would ordinarily not be sustained except as the result of the unreasonal egligent act or omissions of the parent of the child. And, there is substantial risk t hild will suffer serious physical harm or illness

2: On or about September 15, 2011, it was also discovered that the child had increase ktra axial fluid over her frontal lobe which injuries are of such a nature, as would rdinarily not be sustained except as the result of the unreasonable or negligent act or missions of the parent of the child. And, there is substantial risk that the child will suffe arious physical harm or illness

33: Father's previous substance abuse puts this young child at risk of harm or illness a result of the failure or inability of the parent to adequately supervise or protect the chi



## Case #1- Laura DOB: 11/17/2010

- Two noteworthy events: One month before admin.- Dad fell with baby in his arms No head injury or LOC Two weeks before admin.- Laura had choking spell Given chest compressions and back slaps Recovered without incident
- <u>Family history</u>: Mother- 35 years old, bank supervisor Father- 32 years old, self-employed, web designer No other children

- Exam: Healthy, active infant. Wt: 7.3 kg (75%), ht: 65 cm (75%), HC: 42.5 cm (50%), Ant. fontanelle: open, <0.5 cm Cranial nerves: Normal Motor: Normal, unable to sit, no contractures Reflexes: Normal Sensory: Normal, withdraws to finger/toe pinch

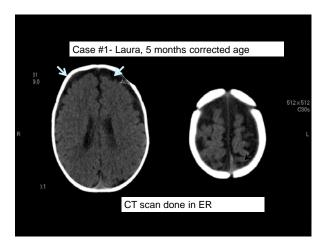



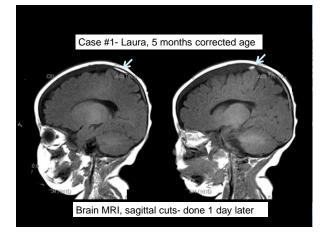



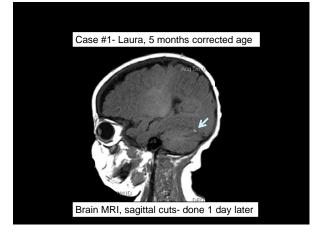







## Case #2- Jonathan DOB:7/1/2009

<u>Birth history</u>: Uncomplicated, full term pregnancy, BW 7 lbs., 8 oz. Vaginal delivery. No perinatal problems. Normal developmental milestones

<u>At 15 months</u>, went to park with grandmother. Fell and bumped his head. No LOC. Later, irritable, tired and vomited. In ER, CT scan- "subdural hematomas of different ages" Admitted for suspected child abuse

Hospital course: Seen by neurosurgeon and ophthalmologist RH observed in both eyes Skeletal survey- Normal Metabolic tests- Normal

Child was removed from home for suspected child abu

### Case #2- Jonathan DOB:7/1/2009

### Two noteworthy facts:

Jonathan had growth spurt at 6 months. HC> 98% During play or anger, rocks back and forth in stroller, thrusting head backwards with some force

Past medical history: No prior hospitalizations or surgeries. Complete review of systems- negative

<u>Family history</u>: Mother is 22 years old, store manager for Victoria Secrets Father is 30 years old, attorney, investment advisor No other children



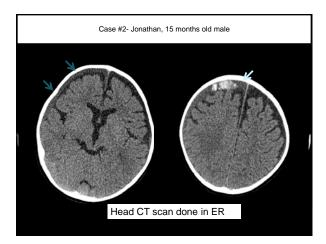

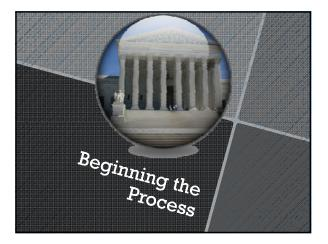

6

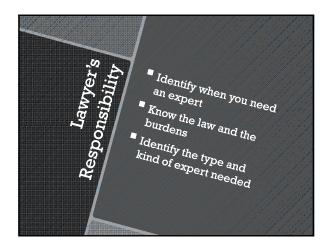



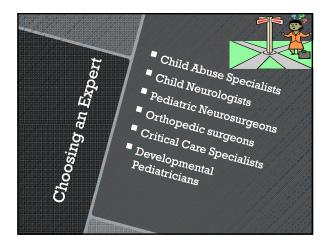

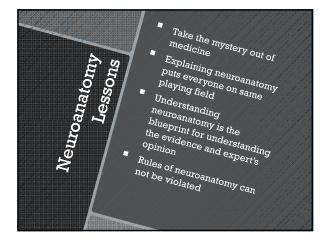

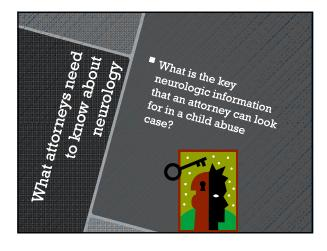



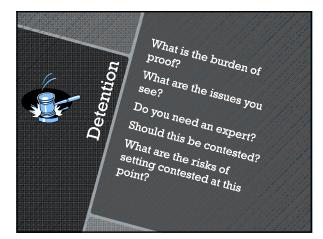

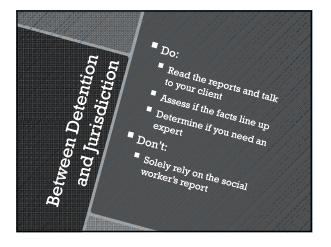



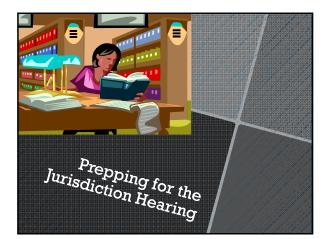



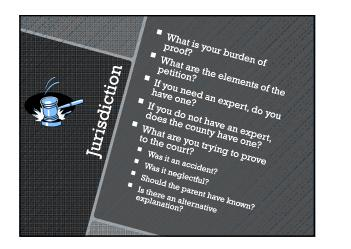

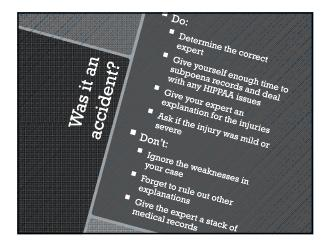



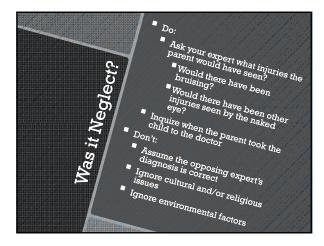



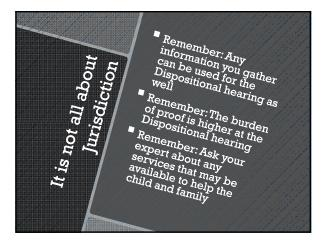

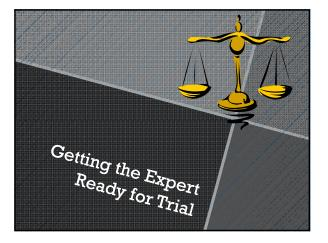

10

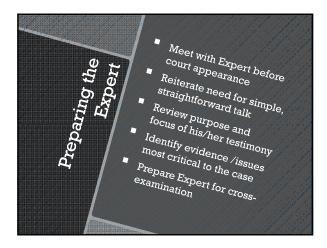



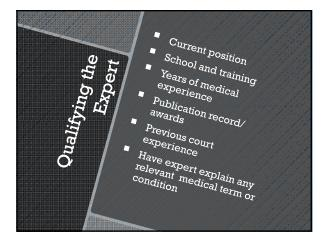

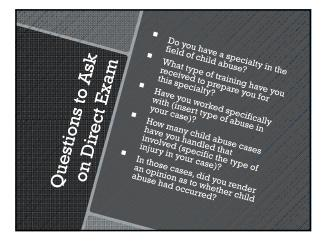

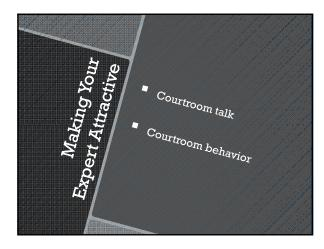



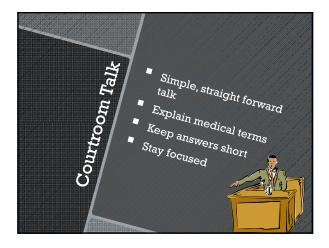



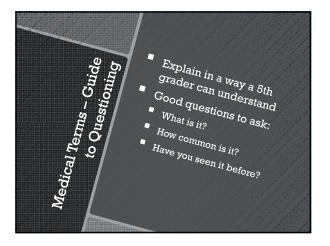



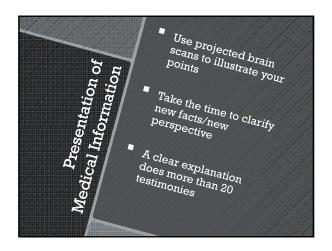

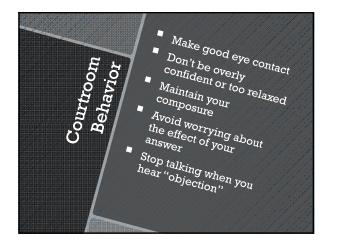

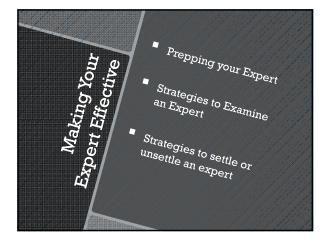

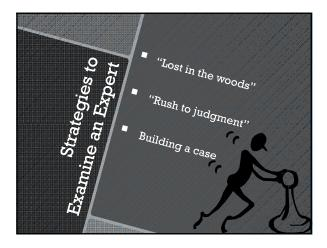



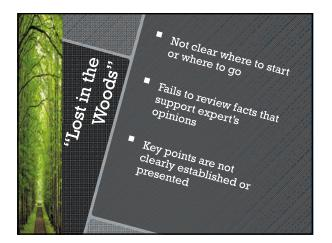

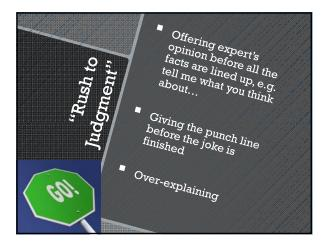









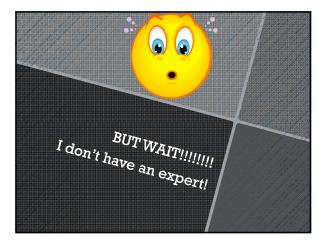

15





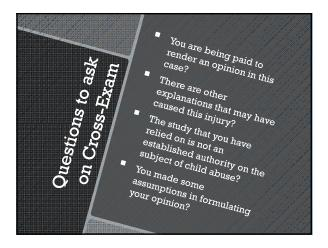

# Case #1- Laura / DOB: 11/17/2010

- More plausible explanation available: 1. Medical disorders put child at risk for RH Retinop. of prematurity puts her at risk
  - 2. Dad's resuscitation= Minor trauma that caused RH and hematoma

  - 4. Extra-axial fluid over brain- normal variant Risk factor for hematoma



